ANGIOPLASTIA MULTIVASO CON STENTS EN SCACEST



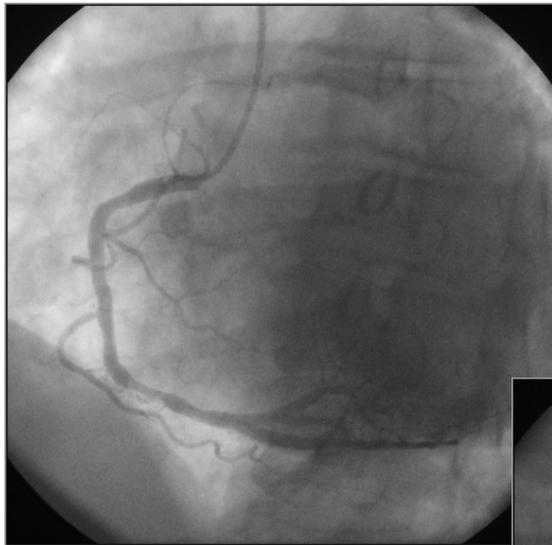

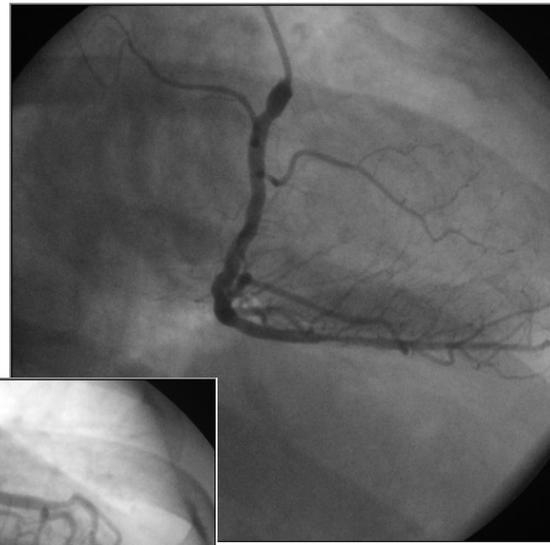

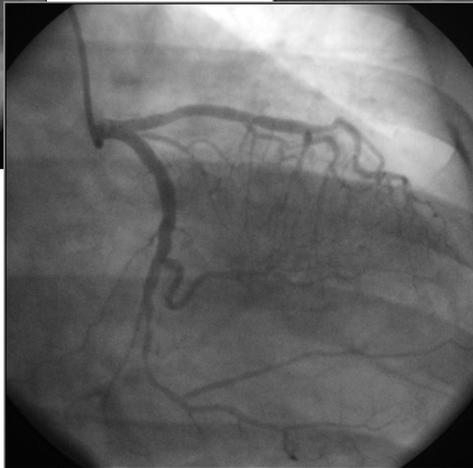

DATOS CLÍNICOS

Paciente mujer de 60 años hipertensa, dislipémica y afecta de artritis reumatoide

De vacaciones en nuestra zona, acude a urgencias por dolor centrotorácico prolongado con elevación de ST en derivaciones de cara posterior

Se activa la alerta de hemodinámica

Coronariografía

Lesión subtotal en Cx



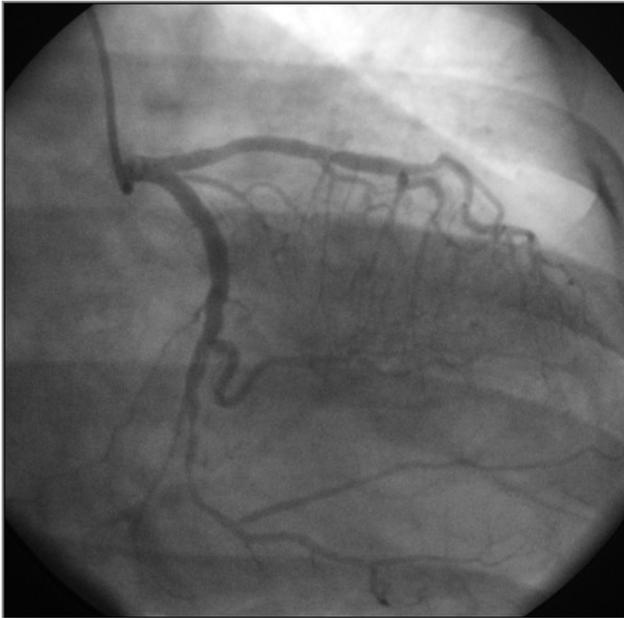

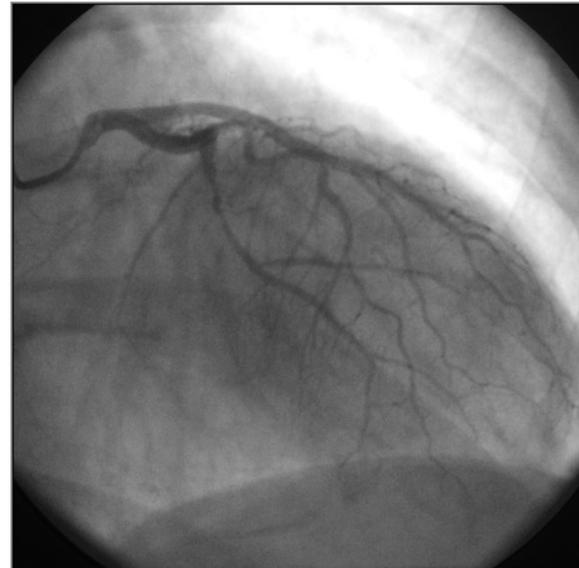

Coronariografía

Lesión significativa en CD distal e IVP



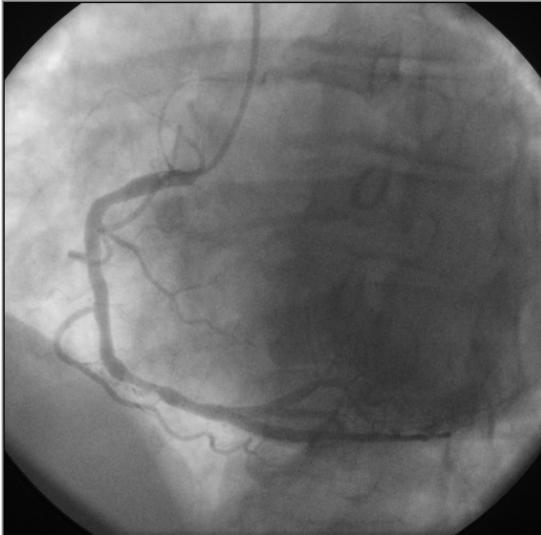

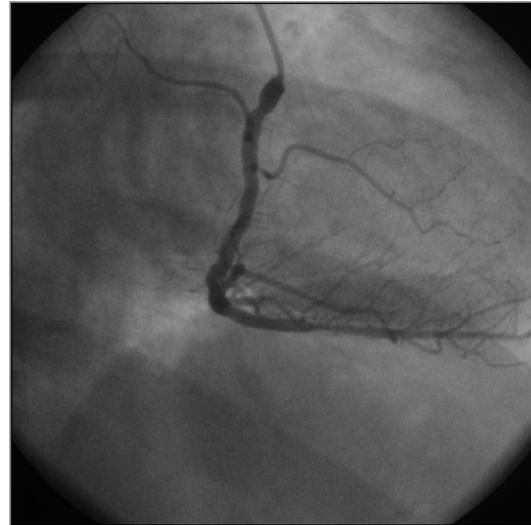

Terapéutico

APTC a Cx: predilatación y stent orsiro 2.25x26



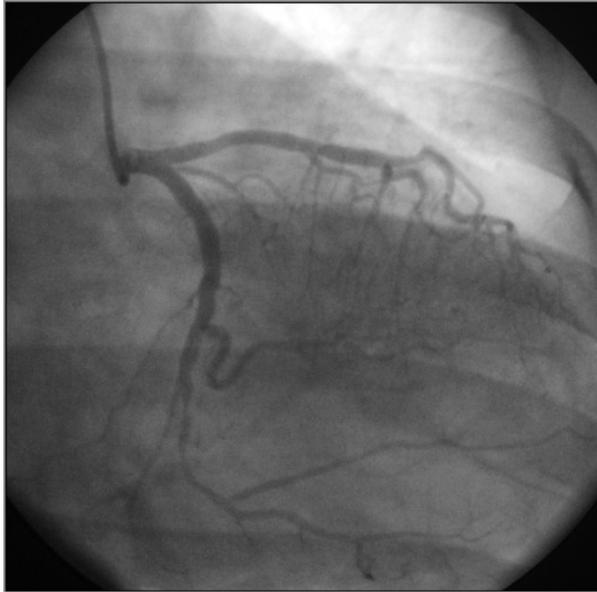

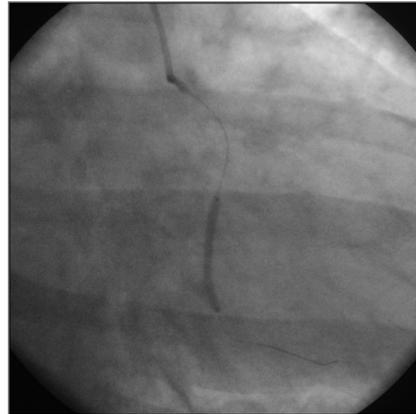

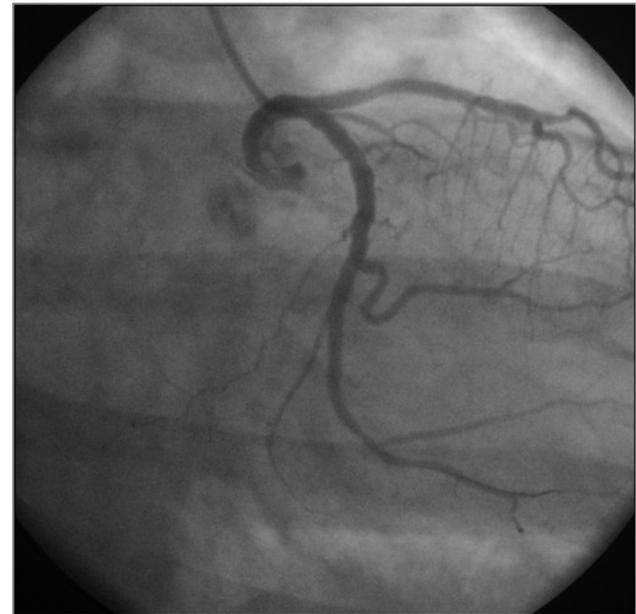

Terapéutico

APTC a IVP: DES directo 2.5x15



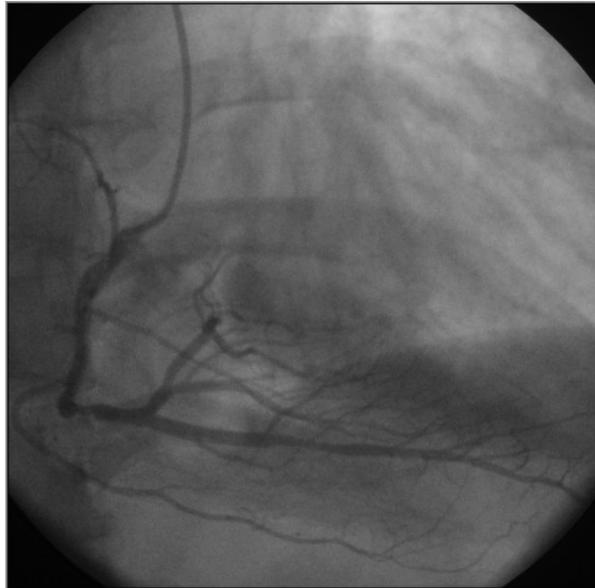

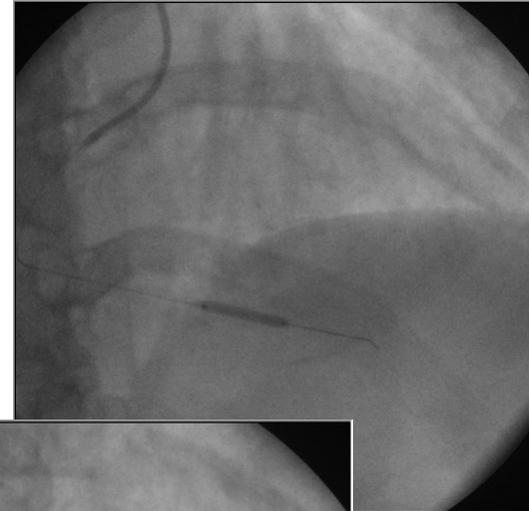

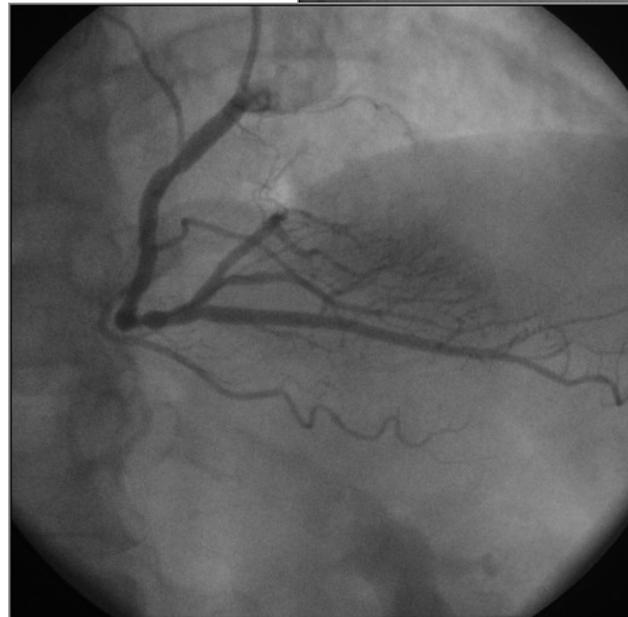

Terapéutico

APTC a CD distal predilatando con balón de 2.5 mm, posterior implante de stent magmaris 3x15 que se sobreexpande con balón no compliante de 3.5 mm



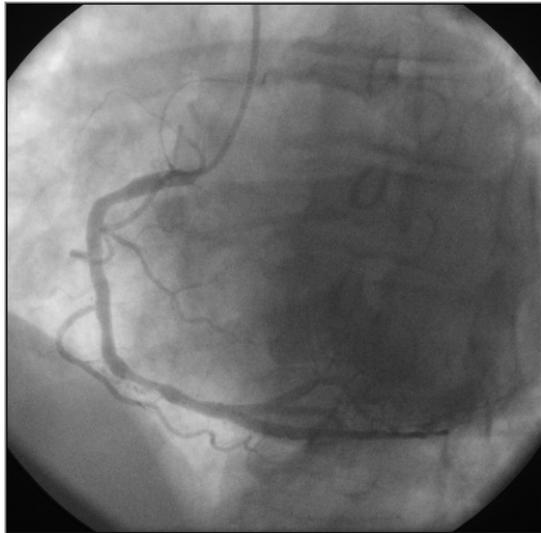

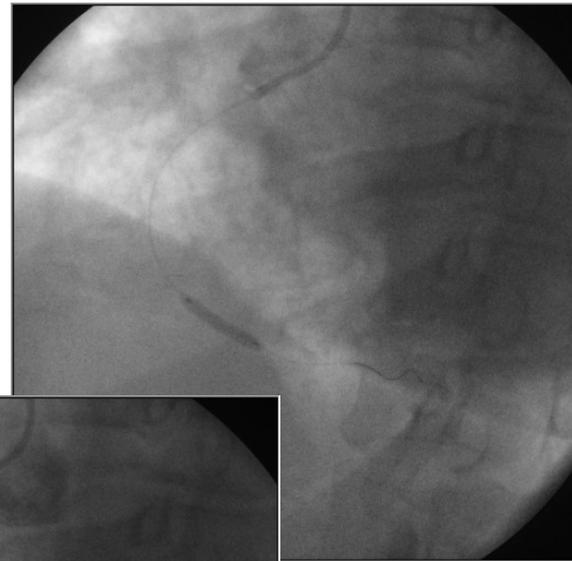

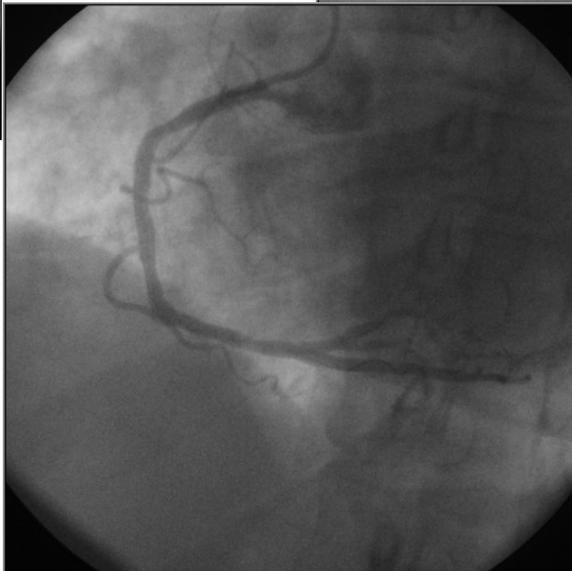

Evolución

La paciente evolucionó favorablemente con pico de CK de 2754, FEVI conservada y aquinesia inferolateral al alta